Modern one stitch ECCE

By
Prof. khaled fawzy
Zagazig university

Is there is still a place for ECCE

- When phaco is difficult, dangerous or unavailable
- Bad unclear cornea, low endoth. count
- Failed capsulorhexsis, posterior capsular rupture during phaco
- Hard mature brown , black and hyper mature cataract[ideal]

Modern ECCE

- Rapid
- Safe
- Less post op. astigmatim

steps

- Corneal valvular keratome incision
- Capsulotomy or rhexsis
 [6mm,circular,releasing incisions at 12 oclock]
- Nucleus delivery with help of viscoelastic
- Irrigation aspiration[may be incomplete]
- IOL implantation[loops at 3 and 9 oclock]
- Take one central 10\0 stitch
- · Complete irrigation aspiration

Modern one stitch ECCE

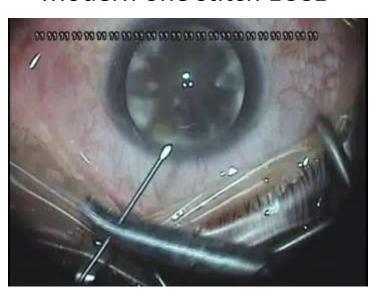

Take home messages

- ECCE is the back up technique for cataract surgeons
- Following the steps described we can do rapid ,safe , less astigmatic ECCE
- in the era of phaco and laser cataract surgery please do not forget to master ECCE

