













Congenital LR anomaly mimic





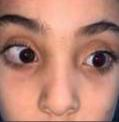

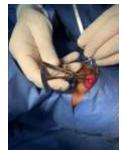

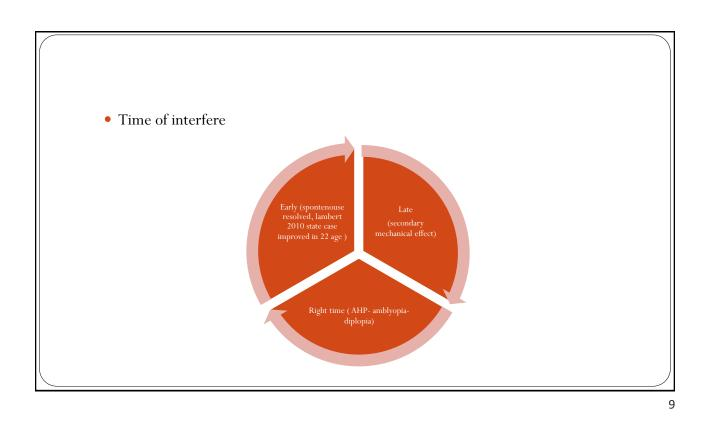

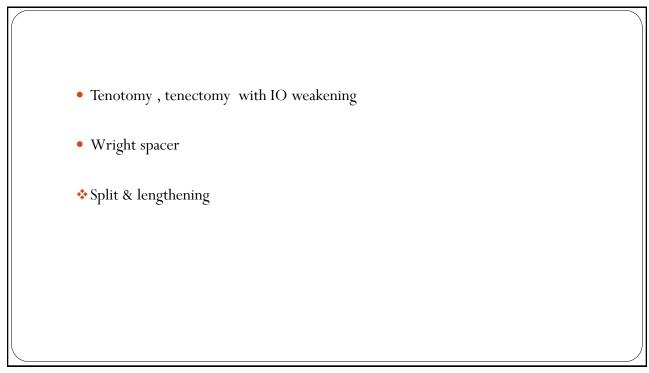

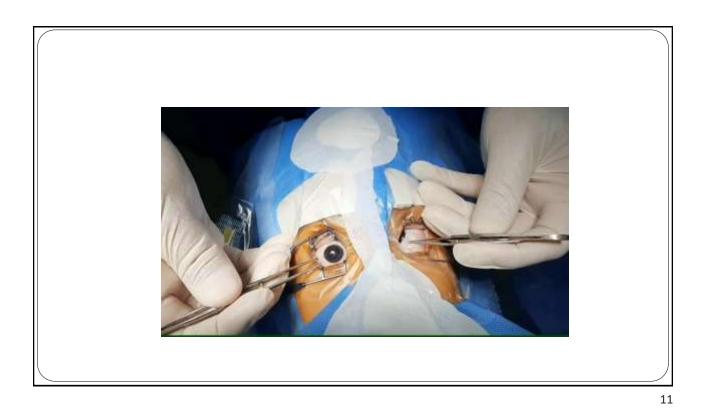





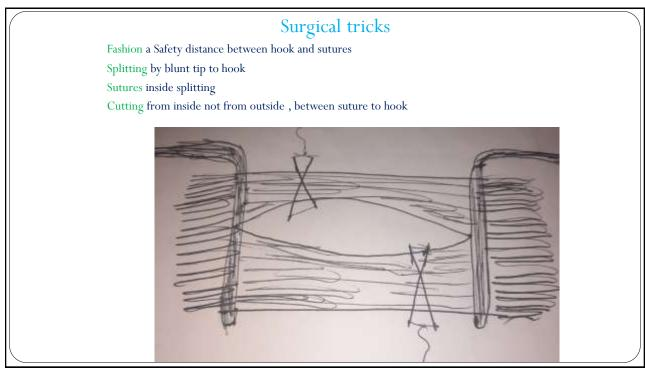

Home message

- Acquired brown should be excluded first (pain is a good sign)
- Old photos & videos are a good tools
- F.D.T is mandatory
- Take your time in observing the ocular motility & A.H.P
- Rapid observation equal signs loss
- Child with complex strabismus always need more than one visit
- Record anew video for each visit
- Don't rush to correct all manifestations at one session , step by step is wise choice
- Tell the parents about possibility of second operation
- Don't forget to observe A.H.P (3 component), lid, changes in palpebral fissure

