# Top five pearls in Intumescent Cataracts

**EOS 2023** 

DR. FATHY FAWZY

WEH

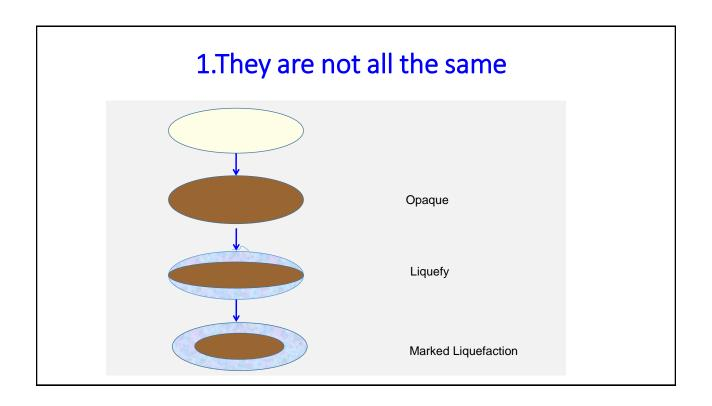

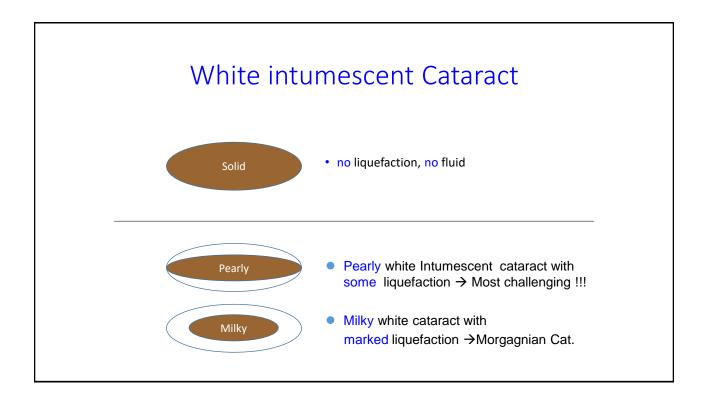

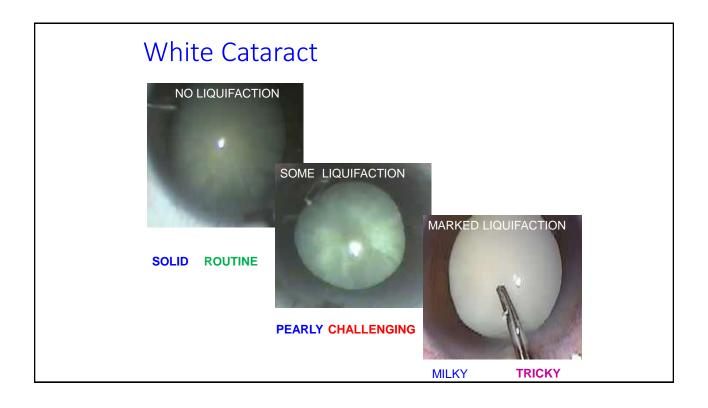

### Capsulorhexis (CCC) is the main challenge

- Visualization of CCC edge (white against white)
- Tendency of CCC to extend ( Argentine flag sign)

### 2. Visualization of capsulorhexis

Needs a good stain to be able to see CCC edge

### How to stain

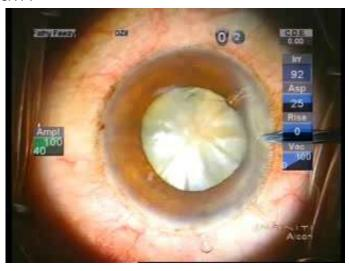

### Air refill

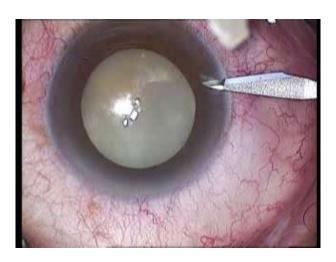

## 3. How to prevent CCC extension (Argentine flag sign )

# Why does it extend? Courtsey to Figueriredo CG et al Brazil



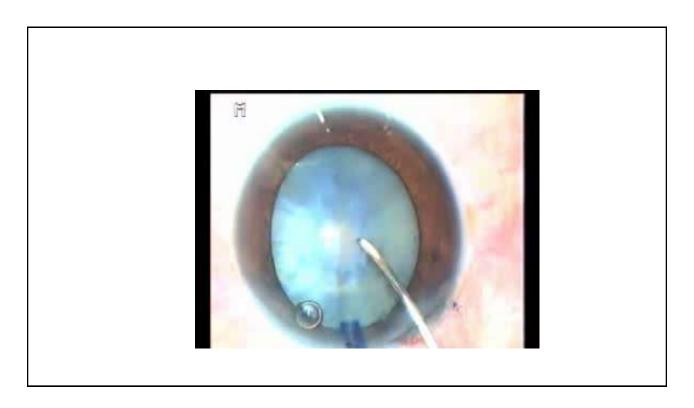

### **How to beat the Argentine flag**

### Spiral rhexis, orange peel, snail track

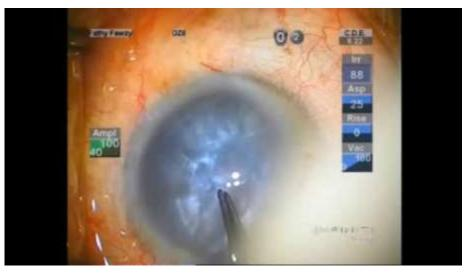

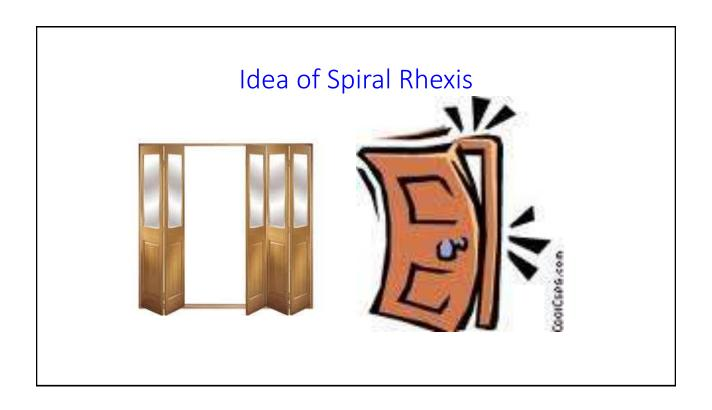

### Two staged rhexis

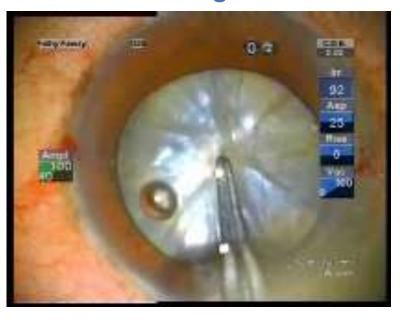

### Needle aspiration

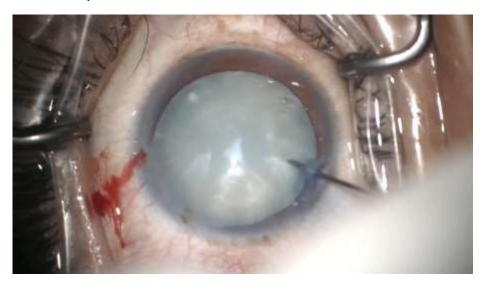

### Animation of milky white cataract

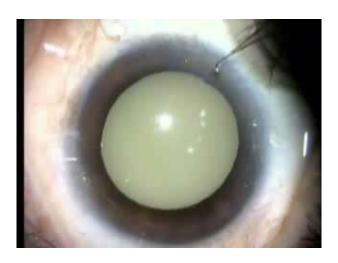



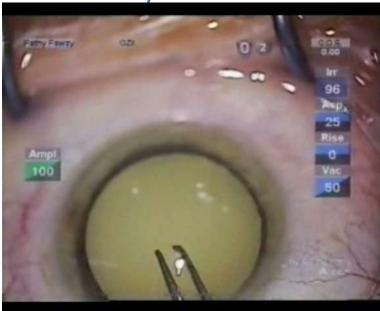





Solid white cataract

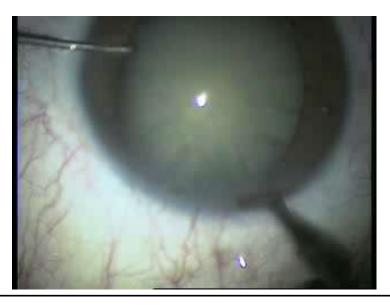

5. Fibrotic anterior capsule

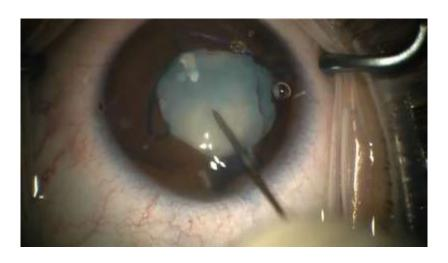

### Take Home Message

- White cataracts are not all the same, they vary in appearance and behavior.
- Understanding behavior of types of white cataract will help to avoid difficulties and complications
- Technique of surgery should vary according to the type of white cataract and surgeons preference

THANK YOU FOR YOUR ATTENTION