Yamane technique, the surgical tips and tricks

Rasha Mousa MD,FRCS MIOR





The original Yamane technique

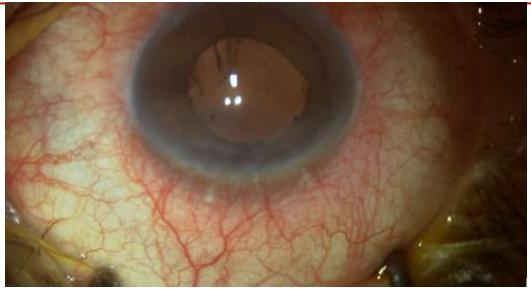





What are the tips in pediatric cases?

- AC maintainer is mandatory
- Tenon ballooning is very easy to happened
- Marfan cases
 - Thin sclera
 - High incidence of RD
- PI





Why do we need to do modifications?

- To make procedure easier
- Instrumental problems
- Nature of the case
- Surgeon preference
- Avoid complications





The Modified Yamane ,Injector assisted haptic fixation

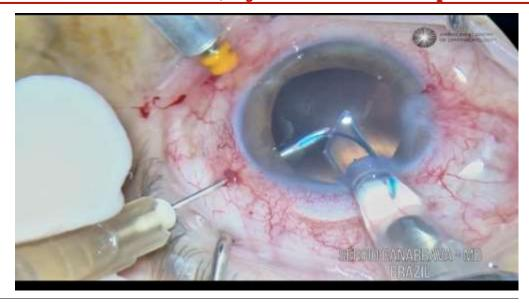





The Modified Yamane, Using 27 G Trocars

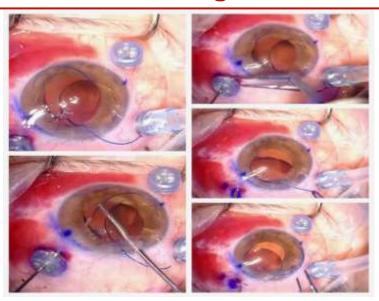





Courtesy of Danielle Cardillo

The Modified Yamane, Using 27 G Trocars

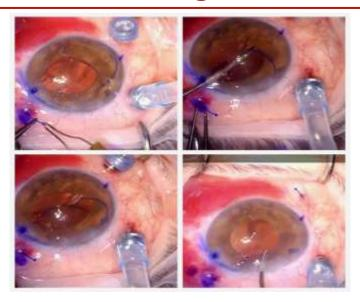



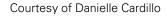



The Modified Yamane, Leading haptic flanging before extrusion of trailing haptic

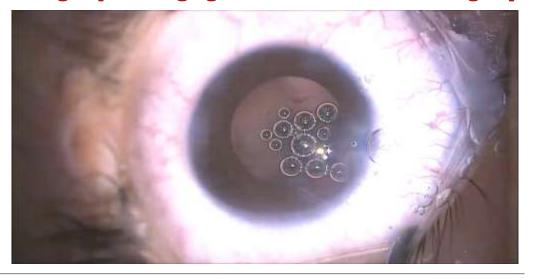





The modified Yamane, Temporary suture

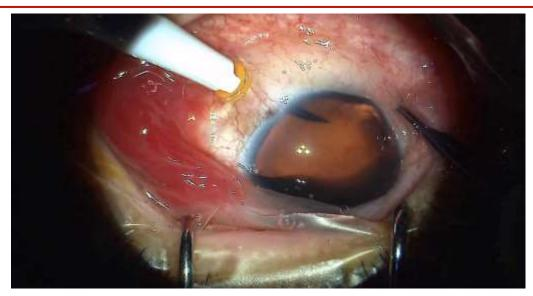





The modified Yamane

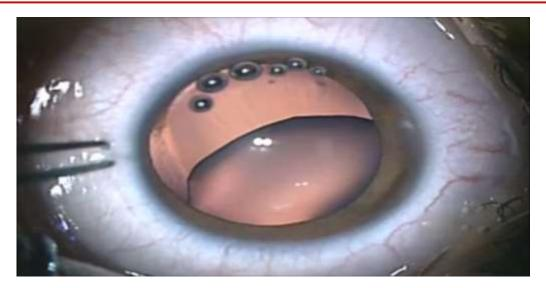





Take home message

- Yamane technique is a valid option in pediatric patients
- Proper preparation will make it easier
- Any modification that will make the procedure easier for you or decrease complications is always welcomed





Thank you

