### Stage 5 ROP: surgery and outcomes

Ahmed Habib, MD FRCS

Ass. Prof. Of ophthalmology, Ain Shams University Vitreoretinal surgery consultant, AlMashreq Eye Center

What does my baby need? What is the success rate?

#### Counseling

- Tell the truth, the whole truth and nothing but the truth
- Arm yourself with evidence based data
- Point out the possible need for multiple surgeries
- Make it bleak but not hopeless
- Give your advice

#### Evidence based data

- Best reported results:
  - Anatomical: 30-35% retinal attachment, 65% failure/lost
  - Visual: 75% LP, 5% of those having form vision

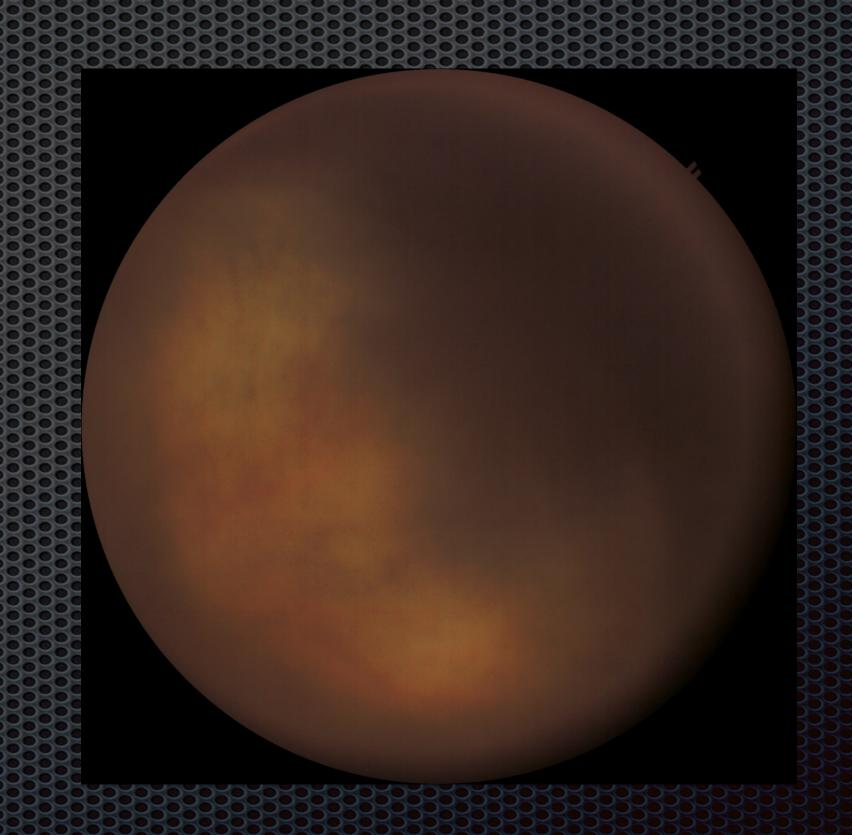

# Different severity levels of Stage 5 ROP

The good (5A)

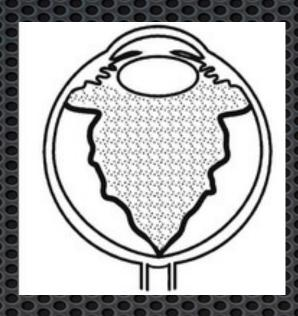

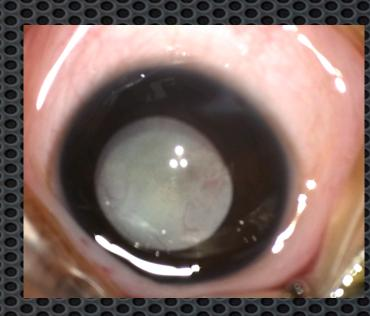

The bad (5B)



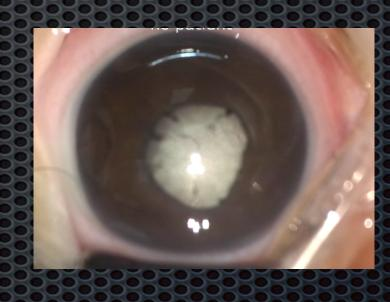

The ugly (5C)

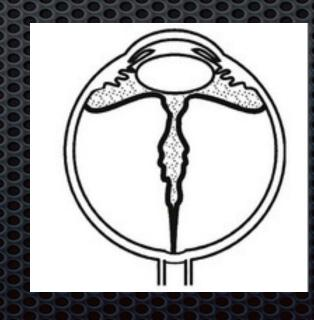

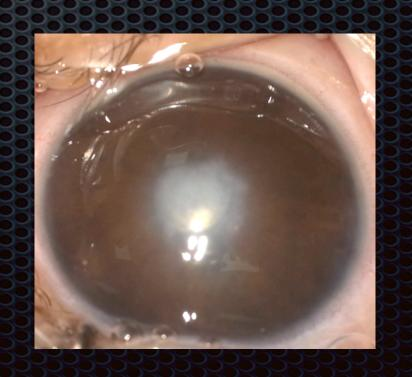

- Open or closed (narrow) funnels or a combination of both
- Retinal folds could be twisted
- In posteriorly narrow funnels, thick vitreous condensations form a "central stalk" attached usually to the disc

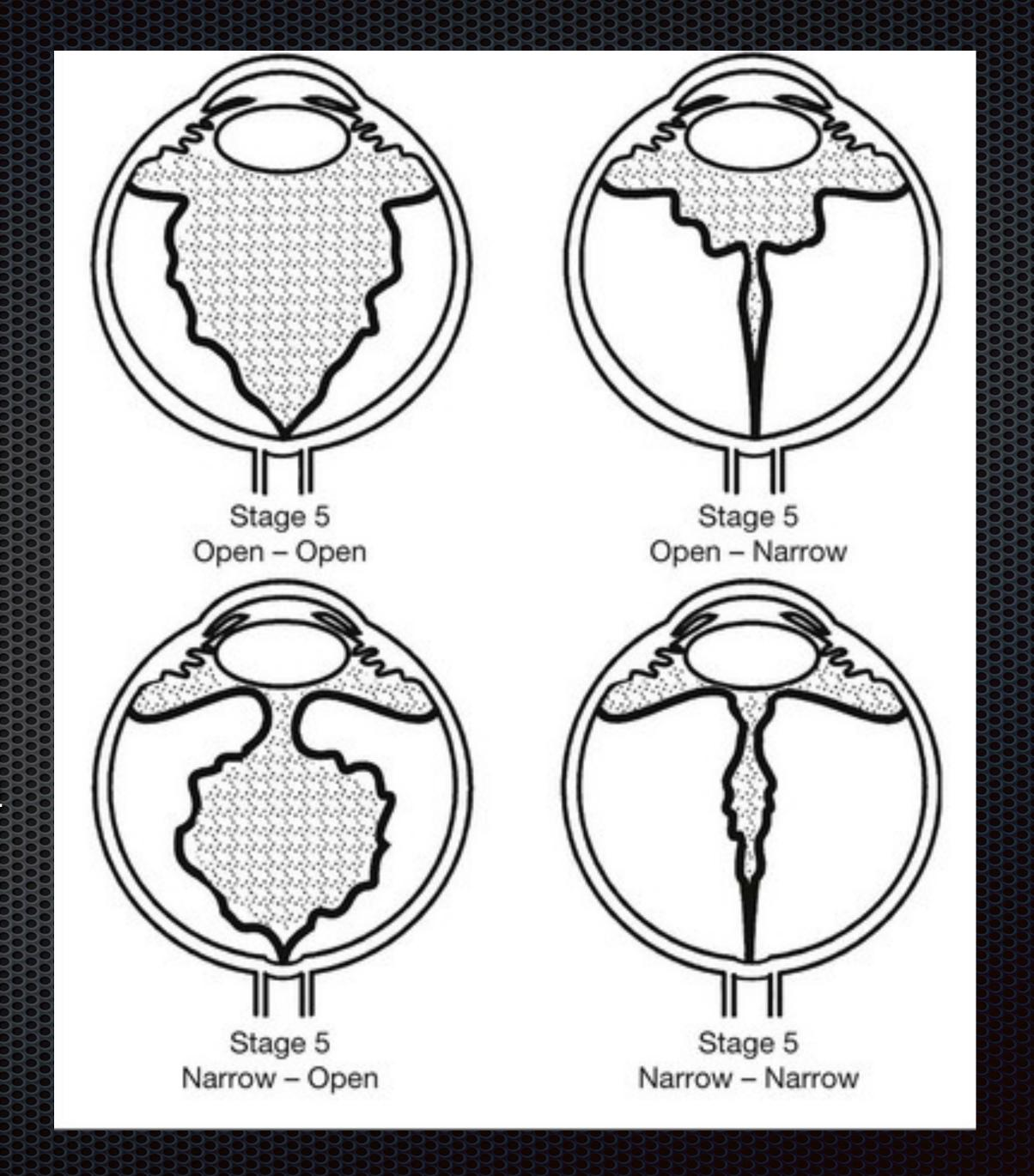

## Surgery

#### Preoperative assessment

- Age
- Bilateral or unilateral
- Expectations of the parents
- Electrophysiology

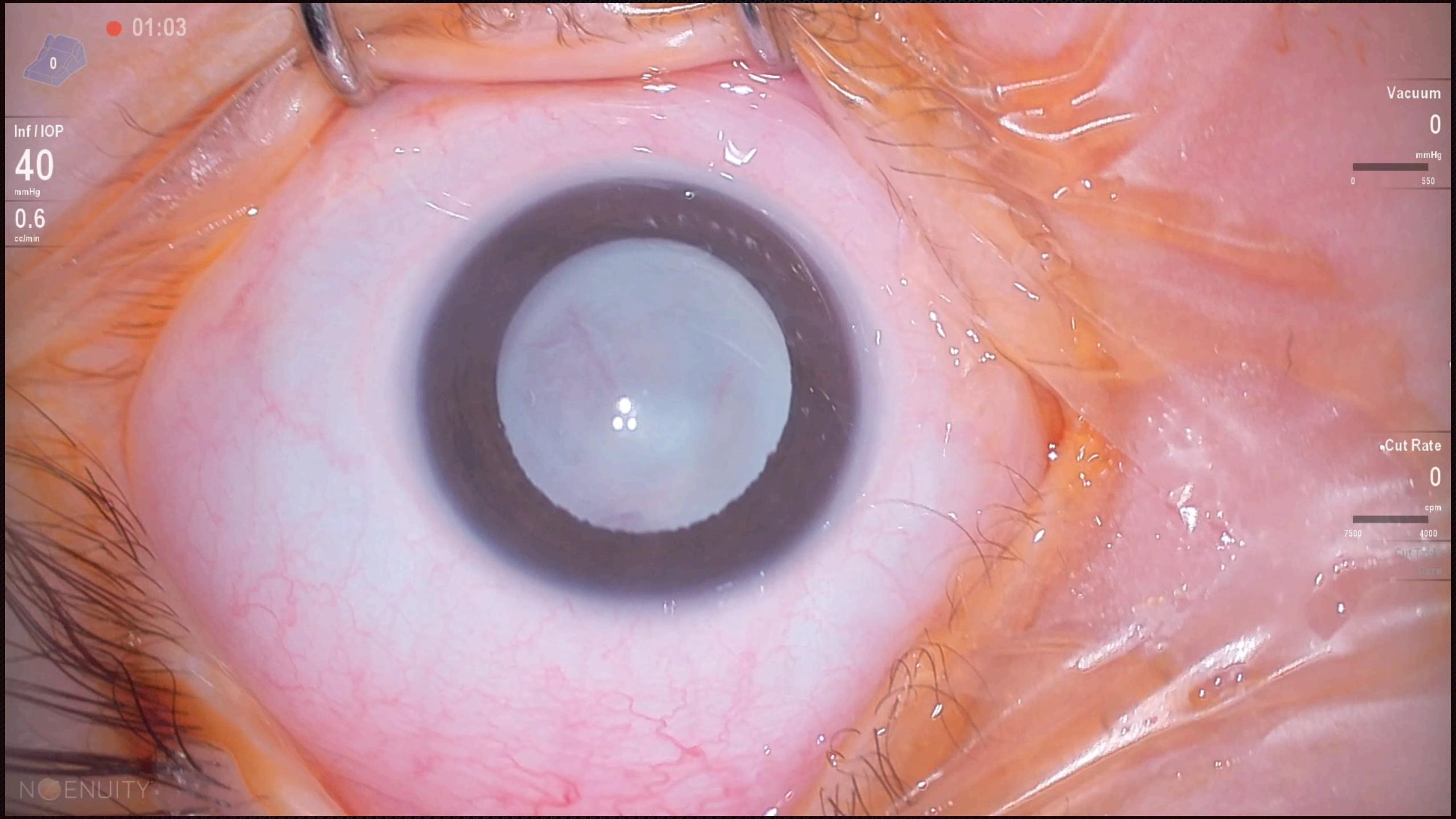

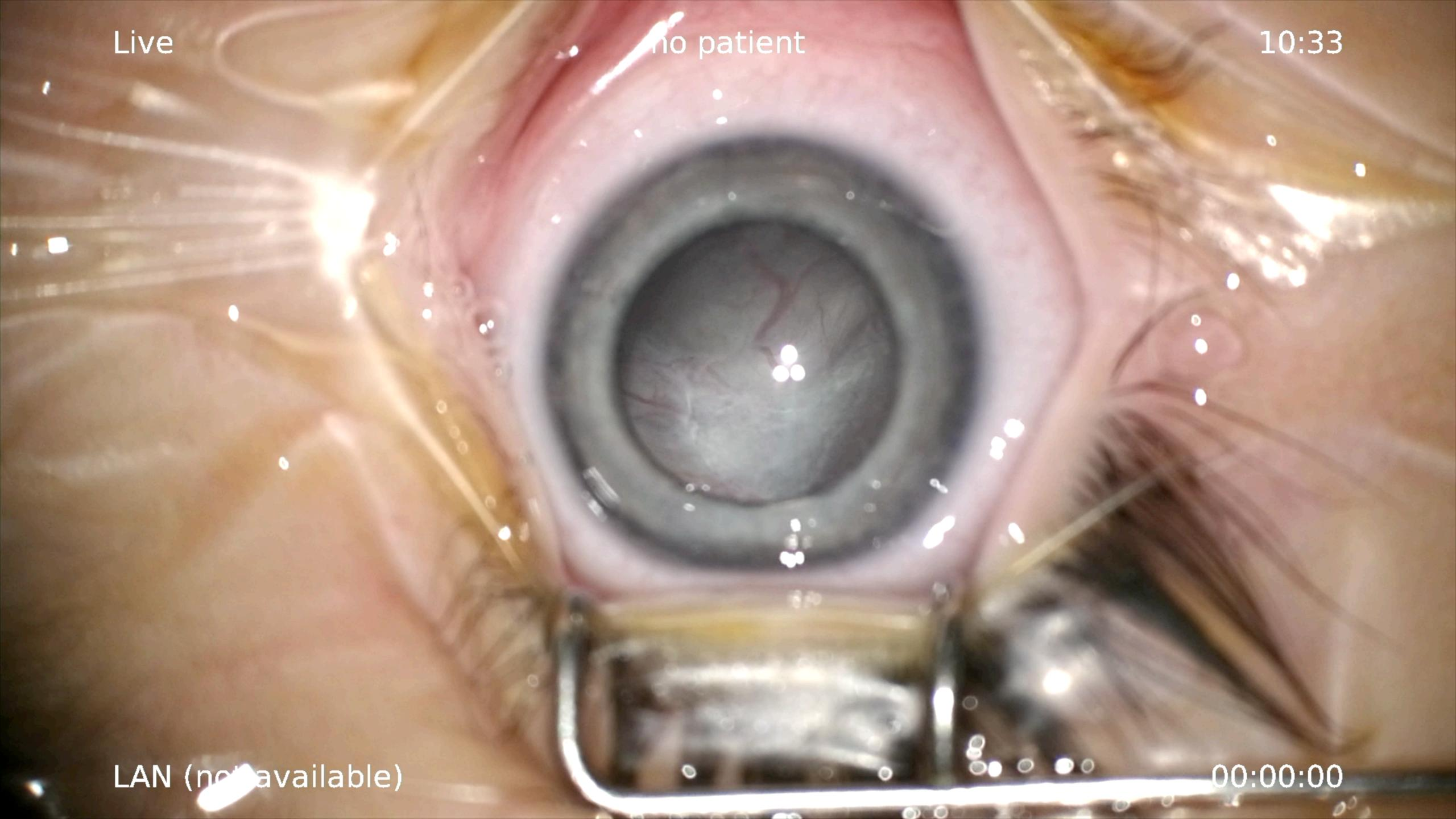

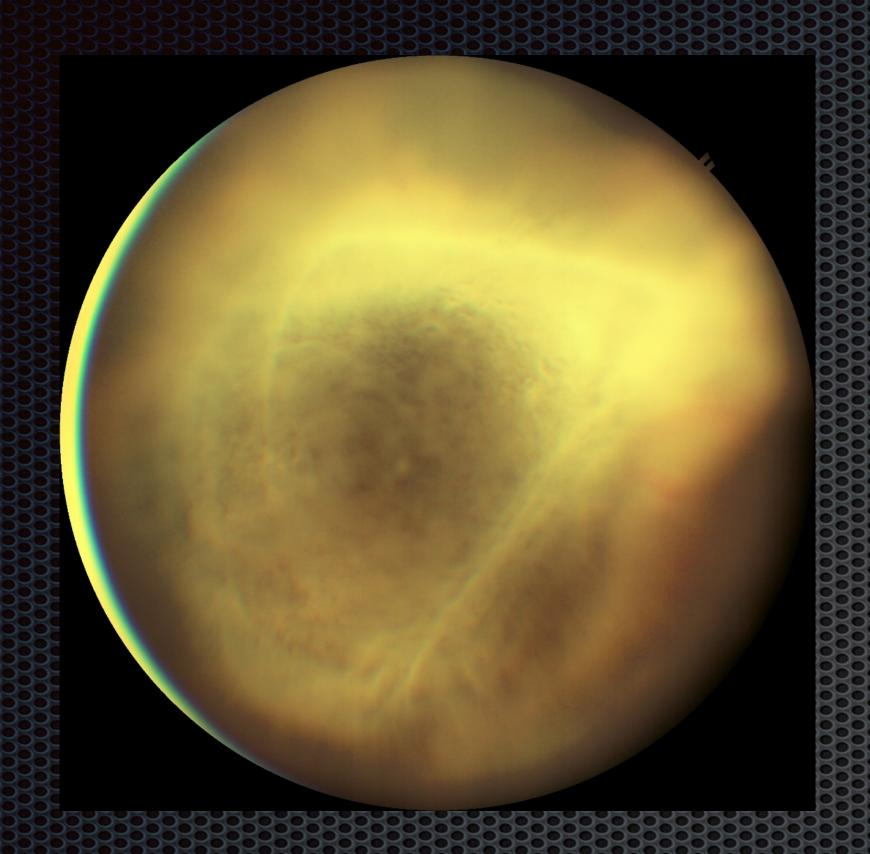

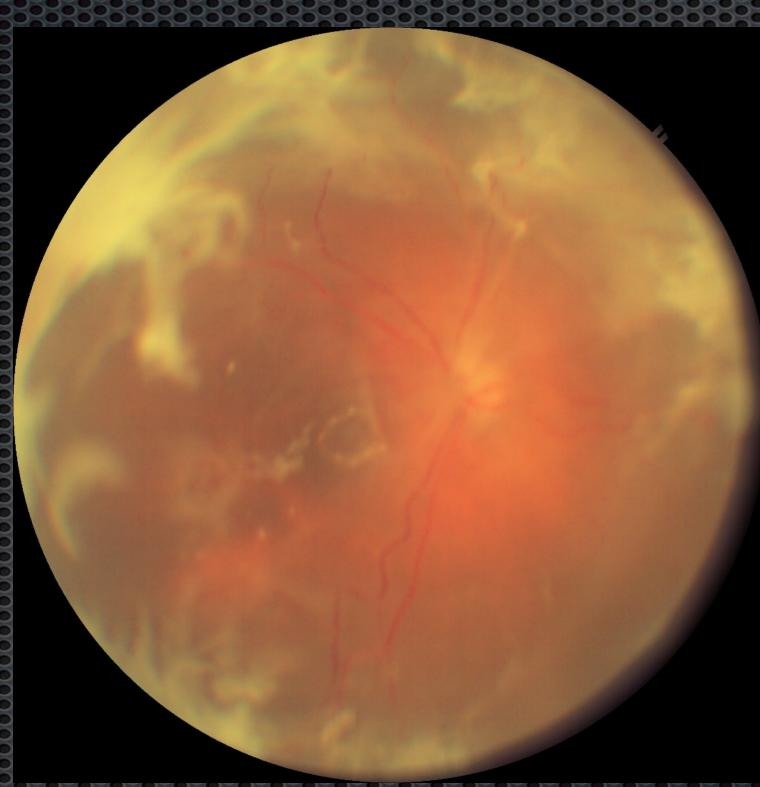

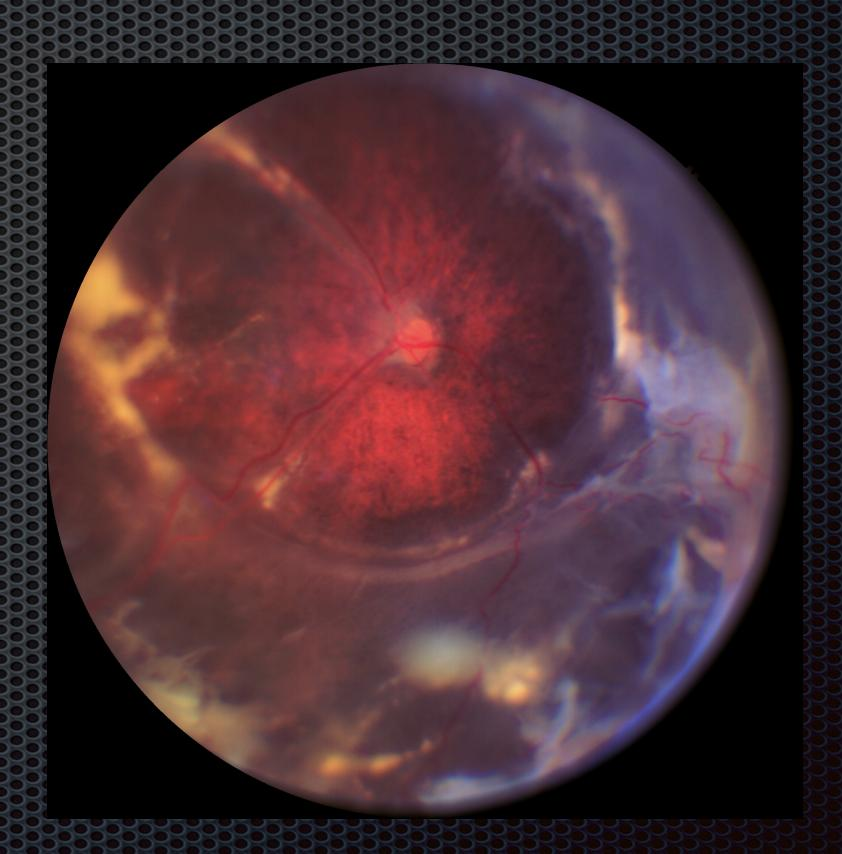

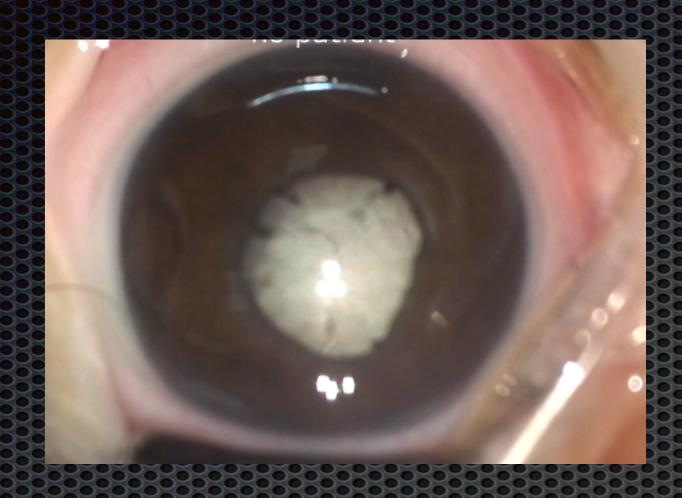

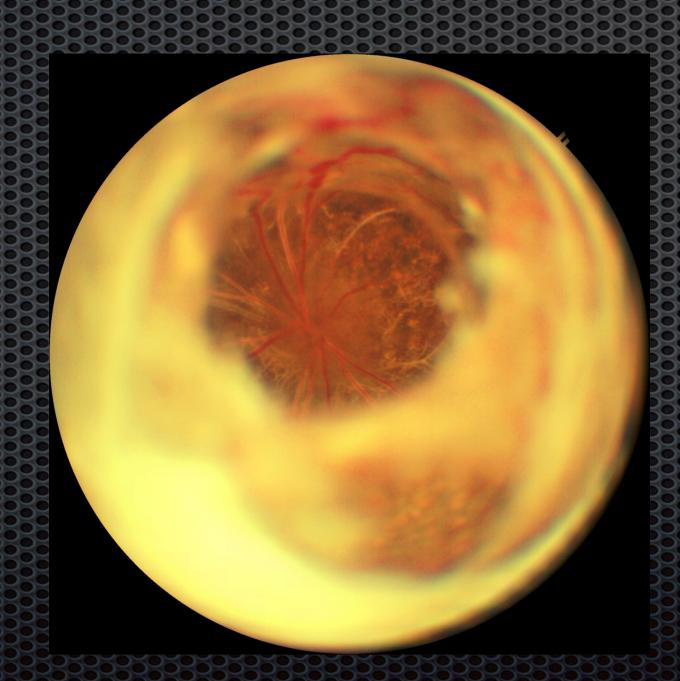

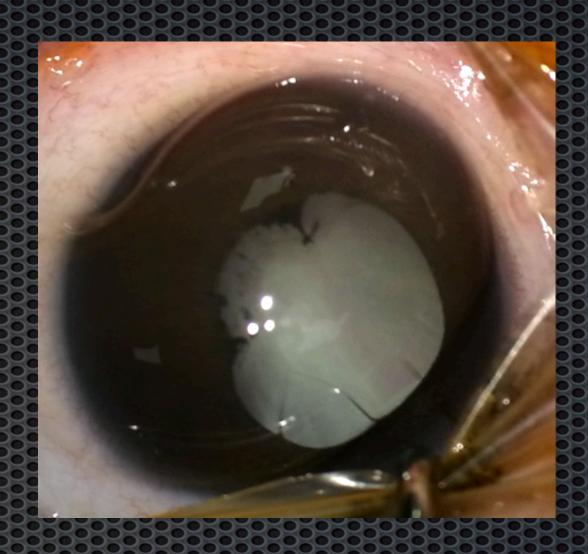

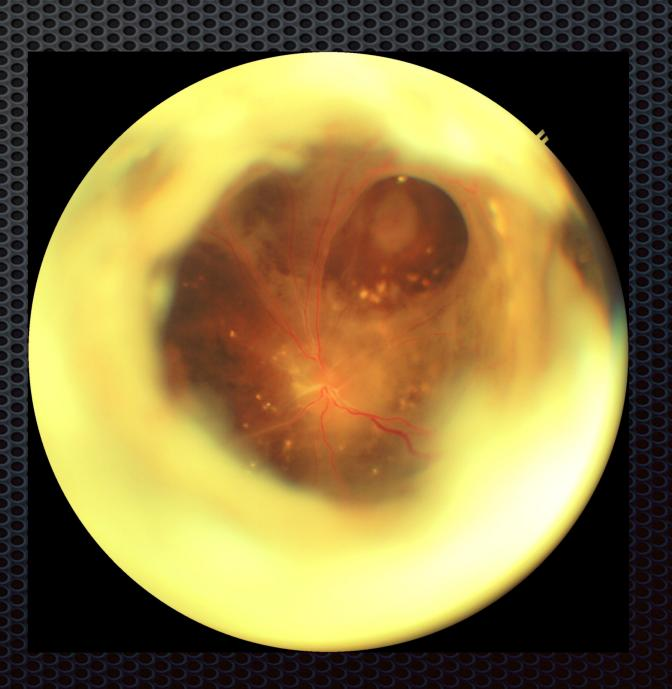

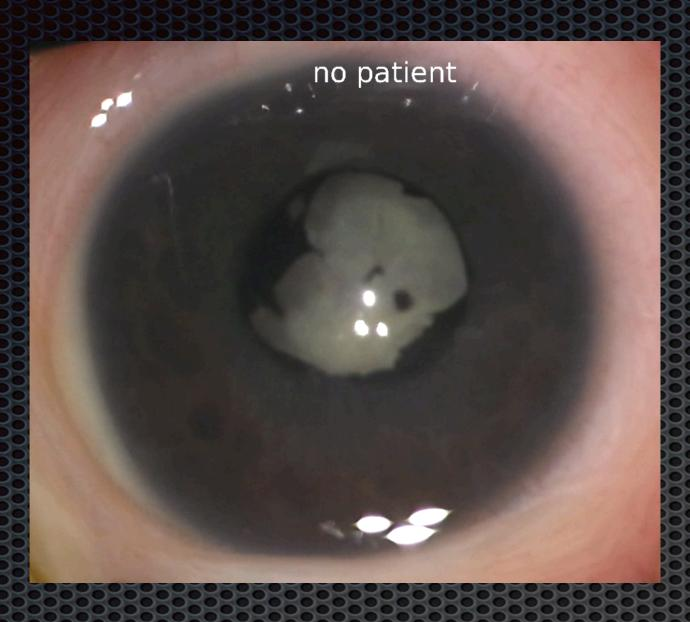

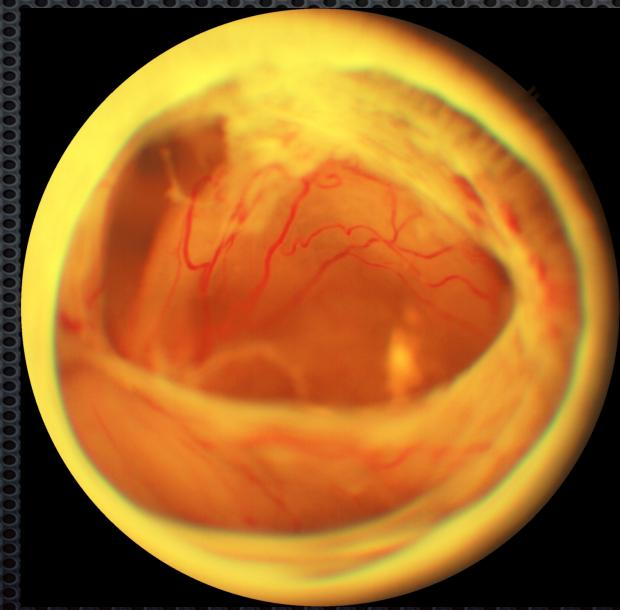

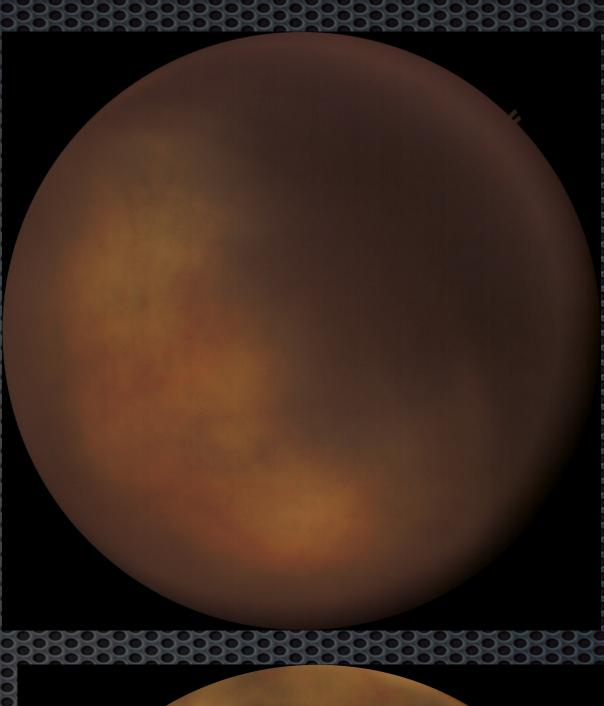

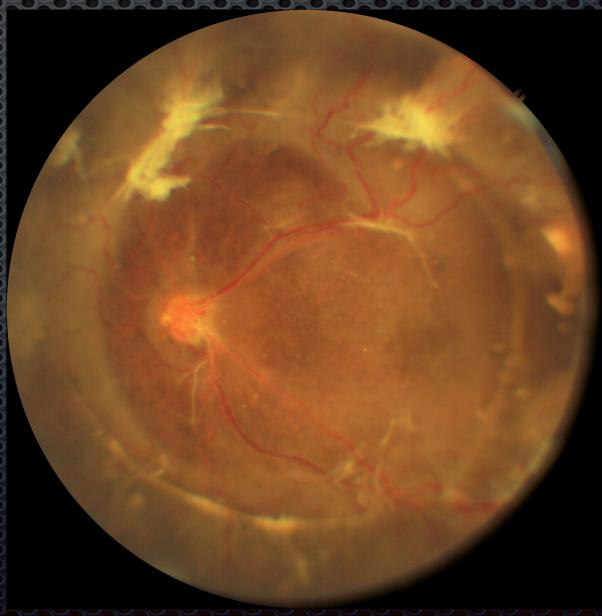

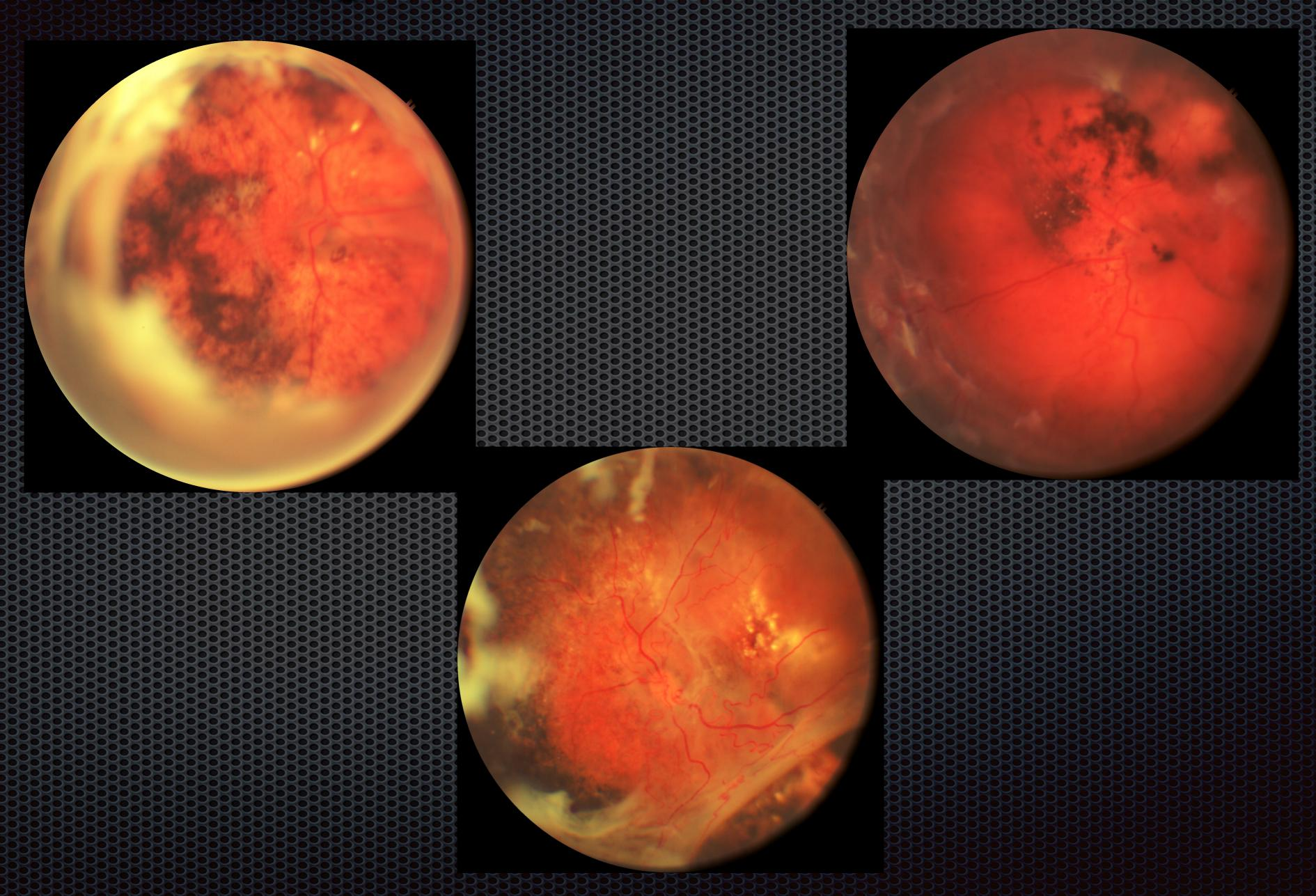

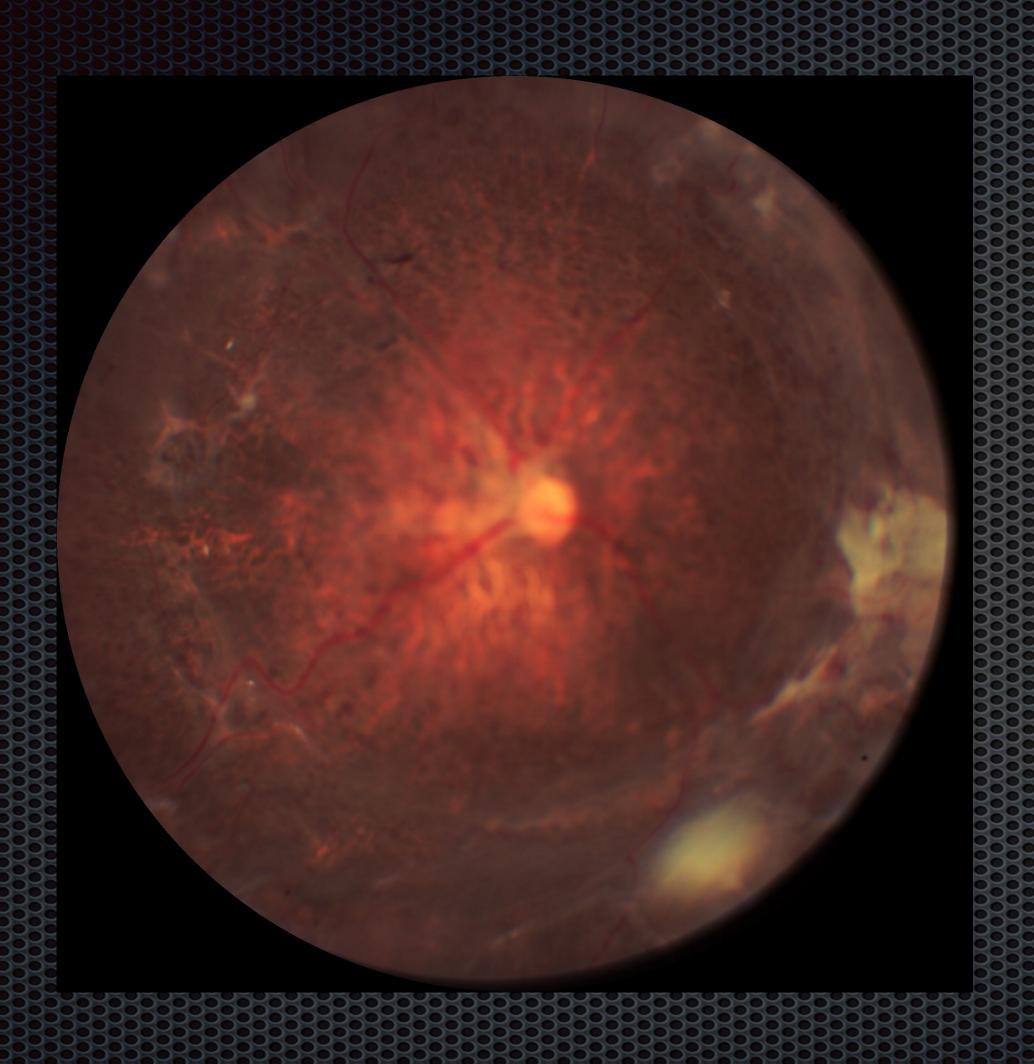



#### Surgical Perspective

- Plan:
  - Midperiphery Center Periphery... 2 forceps
  - Peripheral folds (gutters) should be opened... indentation
- Instruments:
  - Max grips, Shah forceps, Curved and straight scissors
  - Illuminated pic
- Visualization:
  - Ngenuity: better depth of focus, greater magnification, light gain manipulation, group opinions
  - Light: Oblique illumination, chandelier
  - Black HDL BIOM or RESIGHT lens from Oculus

## Thank you