

Case Presentation:

- A 32 year old female patient who did Refractive lens Exchange followed by Lasik 2 years ago.
- She was Diagnosed as **CORNEAL ABCESS!**
- Visual Acuity was CF 4m.



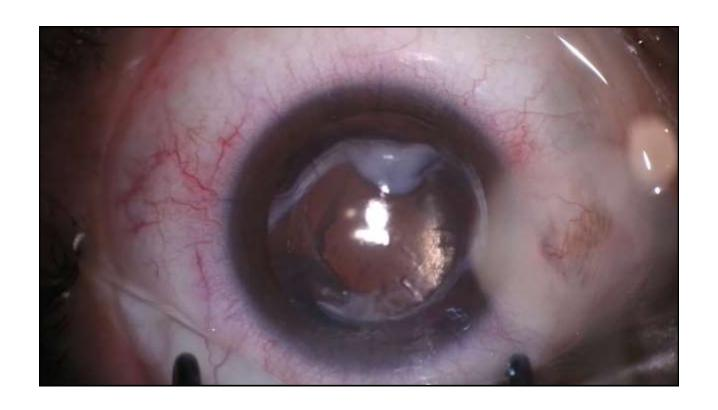

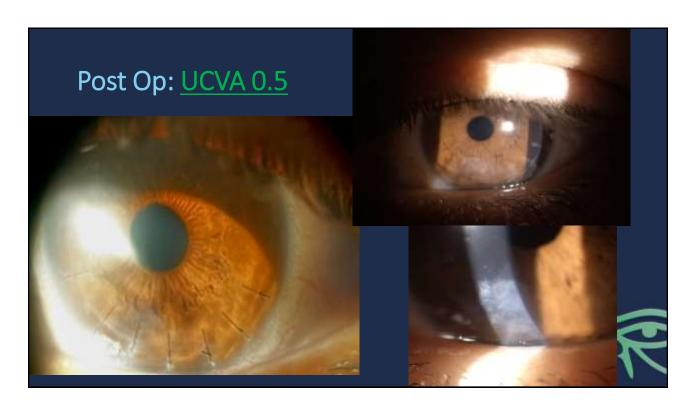





Take Home Messages

- Mark your interface well and identify the edge.
- Be gentle and take your time in dissection.
- Remove the epithelium from the edges.
- Consider taking sutures in severe cases.
- Treat **ONLY** visually significant cases.



THANK YOU

