

Introduction

- DR is one of the leading causes of visual impairment in EGYPT.
- DME: is defined as retinal edema threatening or involving the fovea often resulting in visual loss.
- The most common cause of visual impairment in patients with diabetes mellitus.
- It occurs mainly as a result of disruption of the blood-retinal barrier (BRB),
 which leads to increased accumulation of fluid within the intraretinal layers of the macula.

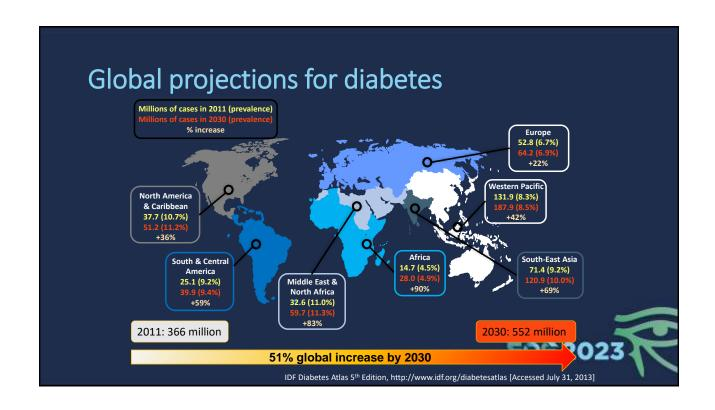

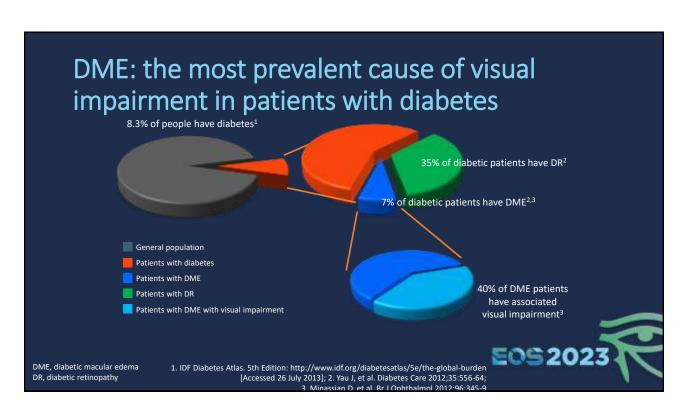

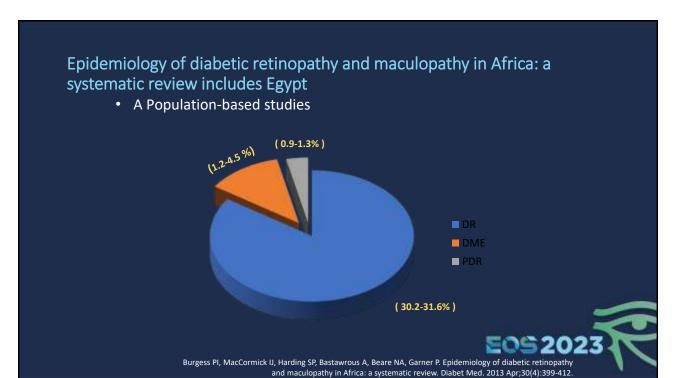

Pathogenesis



Pathogenesis

- The disease evolves as a continuous progression of retinovascular damage leading to:
 - Decompensation of the Blood Retinal Barrier (BRB)
 - Loss of pericytes
 - Basement membrane thickening
 - Changes that favor capillary occlusion and retinal non-perfusion.



Tight junctions maintain integrity of the inner and outer BRB



- Injury to the retina vasculature will initiate an inflammatory response¹
- Breakdown of the BRB due to immune mechanisms has been implicated in a variety retinal diseases^{2,3}

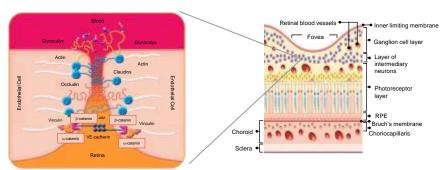

Example of tight junctions that form the outer BRB

Dick JSB, Jampol LM, Haller JA. In: Ryan SJ (ed). Retina (4th edn). Oxford: Elsevier Mosby, 2006. Crane IJ, Liversidge J. Semin Immunopathol 2008;30:165–77.

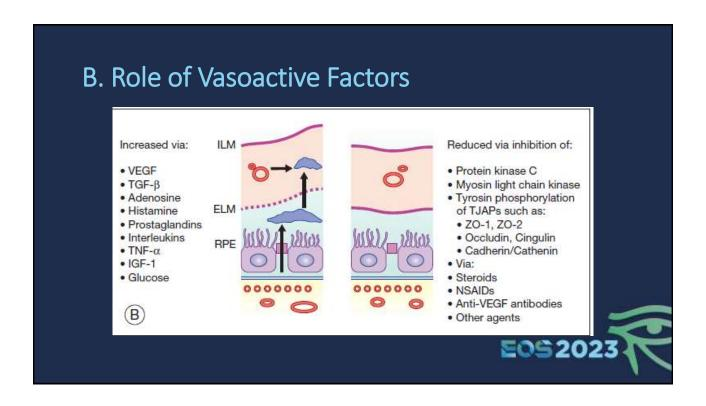

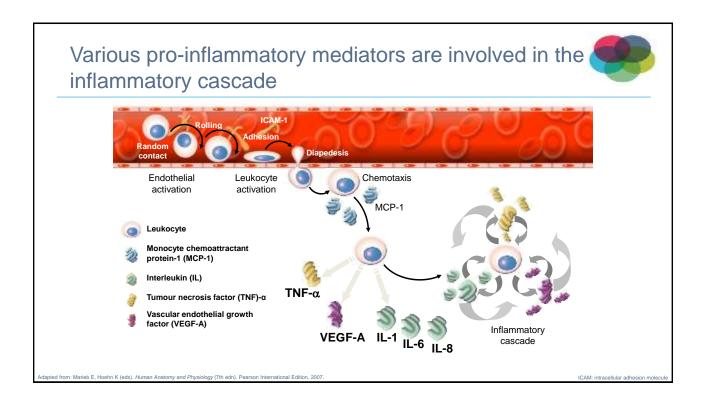

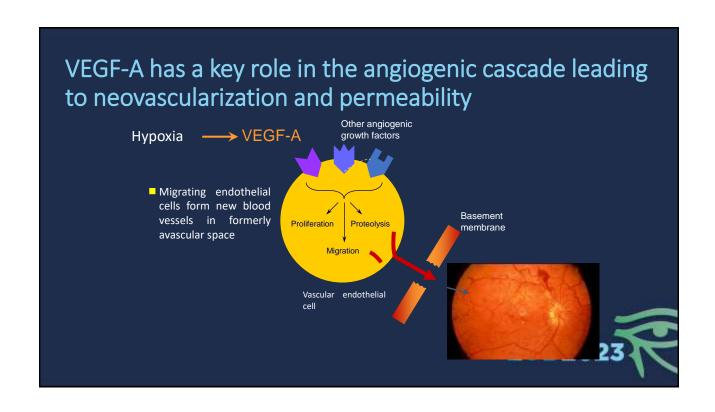

Study	Population	Intervention	Comparison	Outcome Measure	Method
Krepler, et al.	42 diabetic patients for unilateral cataract surgery	Phacoemulsification and in-the-bag implantation of an intraocular lens (IOL)	Unoperated fellow eye	Progression of diabetic retinopathy (EOTRS classification)	Prospective, case control
Squirrell, et al.	50 diabetic patients for unlateral cataract surgery	Phacoemulalfication and in-the-bag implantation of an intraocular lens (IOL)	Unoperated fellow eye	Progression of diabetic retinopathy (EDTRS classification)	Prospective, case control
Flesher, et al.	39 diabetic patients for unitateral cataract surgery	Phacoemulaification and in-the-bag implantation of an intraocular lens (IOL)	Unoperated fellow eye	Progression of diabetic retinopathy (EURODIAB IDOM complications study grading system)	Prospective, case control
Kato, et al.	66 diabetic patients for unilateral cataract surgery	Phacoemulaification and in-the-bag implantation of an intraocular lens (IOL)	Unoperated fellow eye	Progression of diabetic retinopathy (Fukuda Classification)	Prospective, case control
Wagner, et al.	205 diabetic patients for unilateral cataract surgery	Phacoemulaification and in-the-bag implantation of an intraocular lens (IOL)	Unoperated fellow eye	Progression of diabetic retinopathy (EDTRS classification)	Prospective, case control

Effect of cataract surgery on DR and DME

Theories proposed to be implicated:

- ➤Increase of the intraocular levels of various inflammatory mediators as cytokines and IL-6.
- ➤ Increase aqueous levels of VEGF-A.
- Forward movement of the iris-lens diaphragm causing traction on the inner retinal surface.

Risk factors

Preoperative risks:

- ➤ Duration of DM
- ➤ Control of DM (HBA1C)
- >Coexisting morbidities: hypertension, dyslipidemia, renal disease
- ➤ Level of retinopathy
- ➤ Under-treatment of DR
- > Presence of vitreoretinal interface abnormalities (ERMs)



E05202

Risk factors

Intraoperative risks:

- >Type of cataract surgery (Phacoemulsification, ECCE)
- ➤ Duration of surgery
- ➤ Intraoperative complication (PC rent)
- ► Iris trauma
- ➤ Adequate removal of all cortical material
- ➤ Type of the IOL used (?? ACIOLs)
- >IOL material
- >Adequate removal of all Viscoelastic



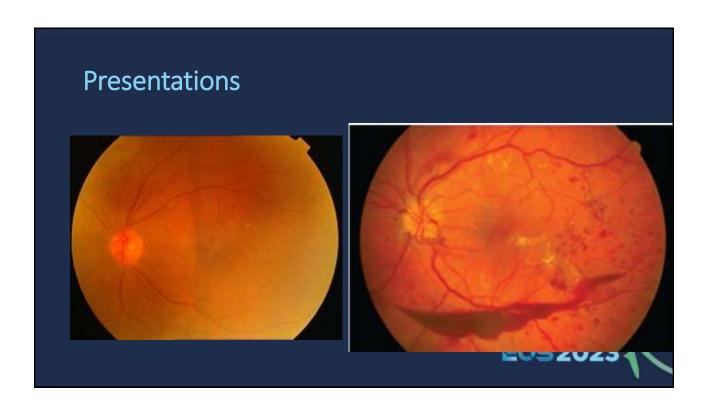

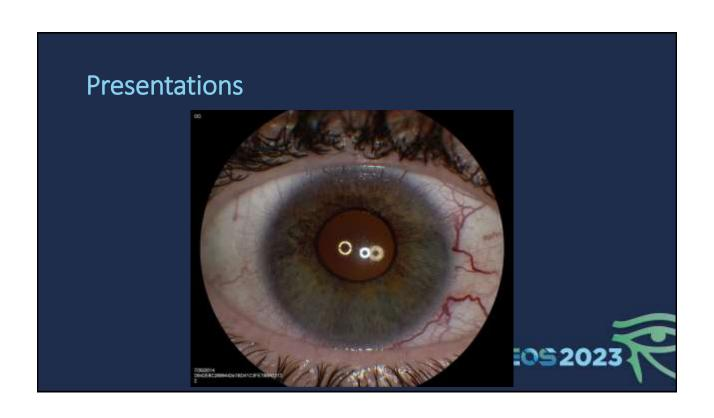

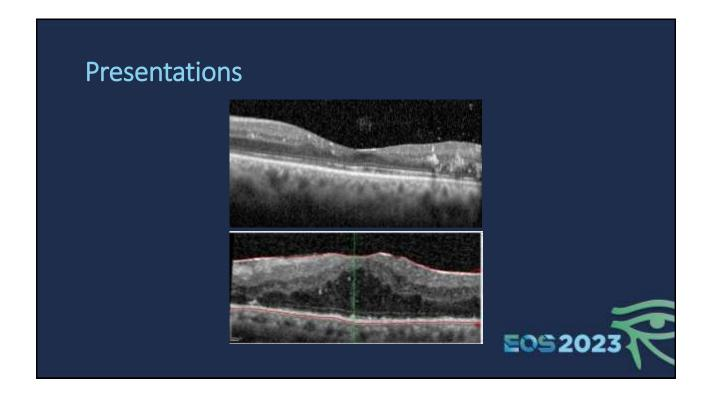

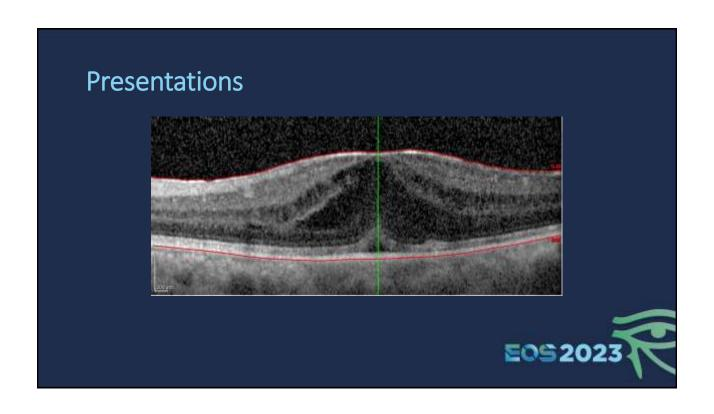

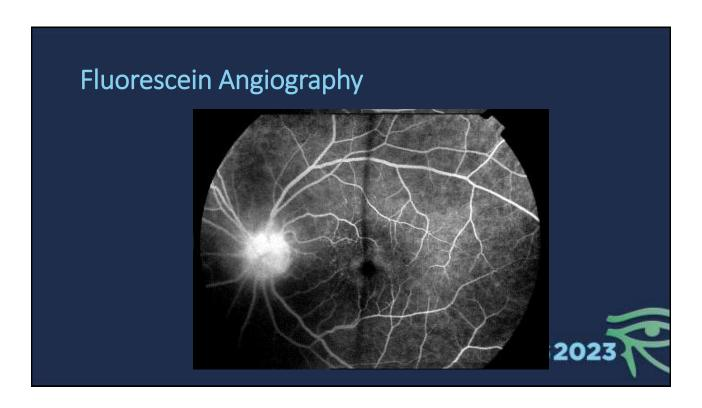

Presentations

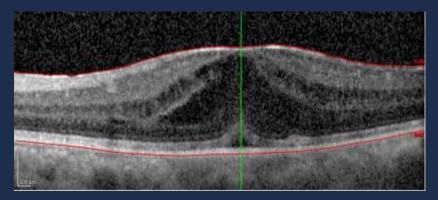

Irvine - Gass Syndrome



How to maximize your results in diabetic cataract extraction



Preoperative considerations

- Adequate glycemic control
- Control of coexisting comorbidities (Hypertension, Dyslipidema, renal)
- Control of diabetic retinopathy:
 - ➤ Anti-VEGF treatment for DME
 - > PRP for PDR and severe NPDR whenever the media opacity permits
- Use of topical NSAIDs one week before operation and continued 3 month postoperative.

Intraoperative considerations

- Proper choice of Phacoemulsification technique.
- Proper choice of type of IOL (hydrophobic lenses)
- Avoid iris trauma or PC rent
- Combine with intravitreal injection of anti-VEGFs in cases of persistent macular edema or presence of retinopathy.
- The use of intracameral unpreserved Dexamethasone.





www.symbiosisonline.org www.symbiosisonlinepublishing.com

Research Article

International Journal of Open Access Ophthalmology

20 9)

Open Access

Effect of Intracameral Dexamethasone Injection at Conclusion of Cataract Surgery on Macular Thickness in Diabetics

Amr Saad Bessa 11, Tamer Mousa Ibrahim 2 and Ahmed Mahmoud Ragab 3

^{1,2,2} Ophthalmology Department, Faculty of Medicine, Alexandria University, Alexandria, Egypt

Received: 31 July, 2017; Accepted: 25 September, 2017; Published: 27 October, 2017

*Corresponding author: Amr Saad Bessa, Assistant professor of ophthalmology, Faculty of Medicine, Alexandria University, Alexandria, Egypt, Tel.: 002 03-4862506 and 002-01227991799; Email address: amrbessa@gmail.com

Design: Prospective case-control study.

Participants: 100 eyes of 100 diabetic patients undergoing cataract extraction.

Methods: 50 eyes received intracameral dexamethasone 0.4mg/0.1ml at the end of surgery and 50 eyes received sham treatment as a control group. The CMT was measured before, one month, and three months after the surgery Conclusion: The CMT of eyes which received intracameral dexamethasone is significantly lower than the control group at the end of first postoperative month, suggesting a possible role of intracameral dexamethasone in suppressing the early inflammatory response that can be linked to post cataract surgery macular edoma in diabetics. A non significant increase in the IOP has been observed in the dexamethasone injected group this makes intracameral dexamethasone injection a possible safe practice at the end of cataract extraction in diabetics.



INTRACAMERAL INJECTION OF DEXAMETHASONE VERSUS INTRAVITREAL INJECTION OF RANIBIZUMAB IN THE TREATMENT OF DIABETIC MACULAR EDEMA IN PATIENTS UNDERGOING CATARACT SURGERY

ALEXMED ePosters

Article 1, Volume 4, Issue 2, June 2022, Page 8-9

Document Type: Preliminary preprint short reports of original research

DOI: 10.21608/alexpo.2022.134991.1397

Authors

Mahmoud Hassan Morsi 1; Amr Bessa 2; Tamer Moussa Ibrahim 3; Marwa Mostafa Ali Mohamed @ 1

Department of Ophthalmology, Faculty of Medicine, Alexandria University

²Ophthalmology Department, Faculty of Medicine, Alexandria University, Egypt

Ophthalmology Department- Faculty of Medicine- Alexandria University

Abstract

Diabetes mellitus (DM) comprises a group of disorders of carbohydrate and fat metabolism manifesting hyperglycemia. Diabetic retinopathy is a microangiopathy resulting from the chronic effects of the disease, retinal vascular changes dominate the clinical manifestations of disease and are directly implicated in the macular edema and neovascularization that represent the principal causes of vision loss, cataract develops and progresses more frequently, rapidly, and at an earlier age in patients with diabetes. Diabetic ME seems to be the most common reason of poor visual outcomes in diabetic patients after cataract surgery. Anti-VEGF is the current first-line therapy for CI-DME. Steroids are a suitable treatment option for DME, due to their anti-inflammatory properties. Intracameral dexamethasone injection appears to be an effective and safe practice to be adopted in any diabetic patient undergoing cataract surgery. AIM OF THE WORK:

The aim of the present study was to compare the effect of intracameral dexamethasone 0.4 mg/0.1 ml injection at the conclusion of cataract surgery extraction to diabetic patients with diabetic macular edema on the central macular thickness (calculated by preoperative and postoperative OCT) to the effect of intravitreal Ranibizumabanisction actions conclusion of cataract extraction surgery to diabetic patients with diabetic macular edema on the central macular actions (calculated by preoperative and postoperative OCT).

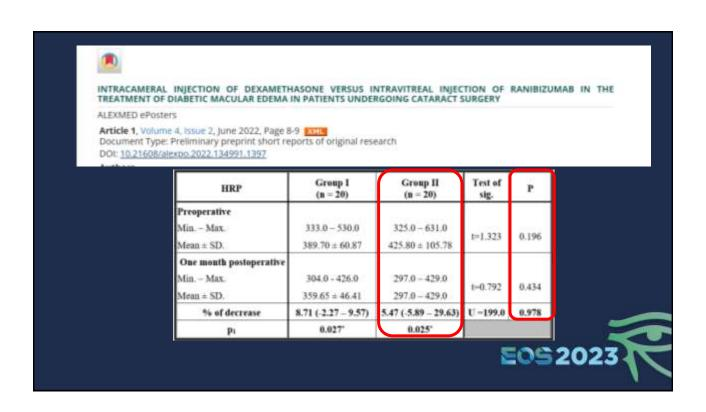

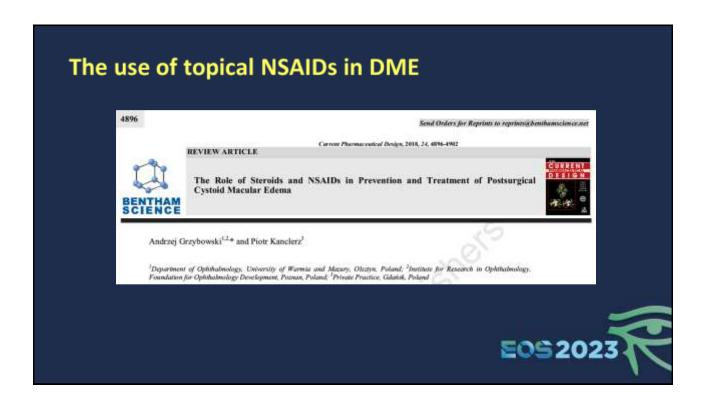

The use of topical NSAIDs in DME

Table 2. Risk factors for pseudophakic cystoid macular edema in eyes undergoing cataract surgery.

	Relative Risk (95% CI)		
Diabetes	No signs of retinopathy	1.8 (1.36-2.36)	
10	Presence of diabetic reti- nopathy	6.23 (5.12-7.58)	
	Presence of proliferative diabetic retinopathy	10.34 (5.13-20.85)	
Ep	5.60 (3.45-9.07)		
Ret	4.47 (2.6-5.92)		
Previous	3.93 (2.60-5.92)		
	2.88 (1.50-5.51)		
Posterior capsu	2.61 (1.57-4.34)		

Source: Chu CJ, Johnston RL, Buscombe C, et al. Risk Factors and Incidence of Macular Edema after Cataract Surgery: A Dutabase Study of 81984 Eyes. Ophthalmology 2016; 123(2): 316-323.



